

Keratin Granuloma

Pearls

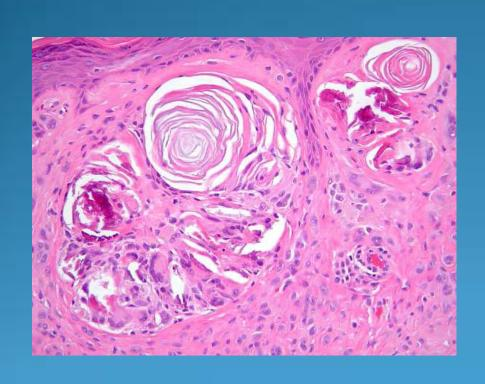

 Nodule with cholesterol clefts and flakes of keratin surrouned by foreign body-type giant cells